Eccrine Poroma

Pearls



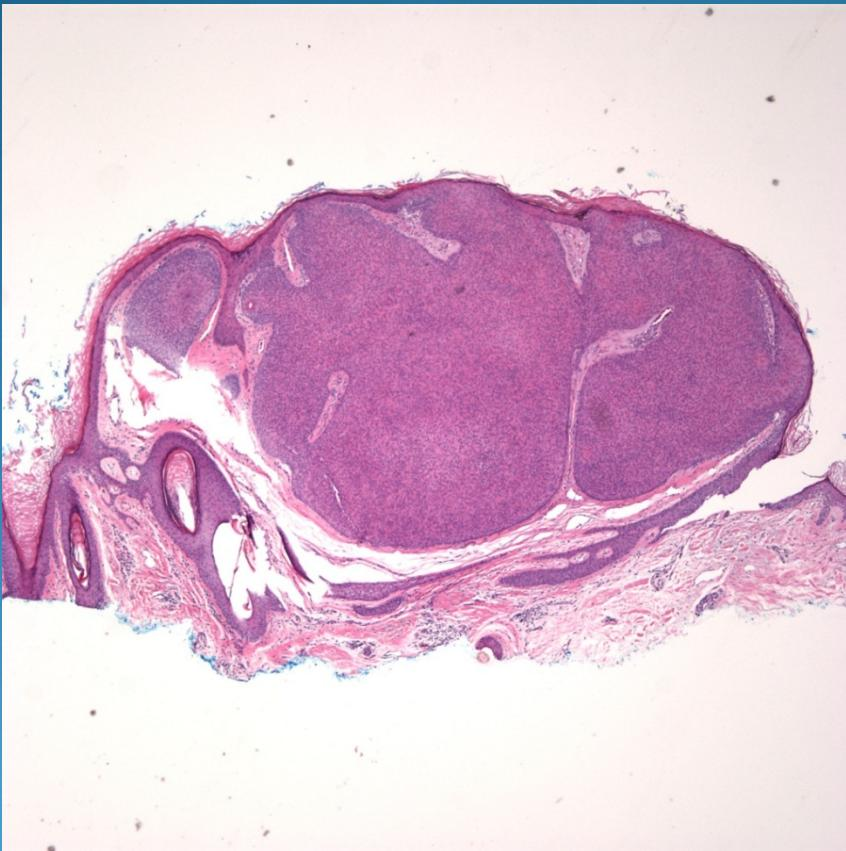

- Circumscribed tumor connected to the epidermis pushing into the dermis
- Focal ductal differentiation
- Uniform squamous epithelial cells with minimal overlap
- Perivascular hyalinization